

Health Technology Assessment of Positron Emission Tomography (PET) in Oncology - A Systematic Review

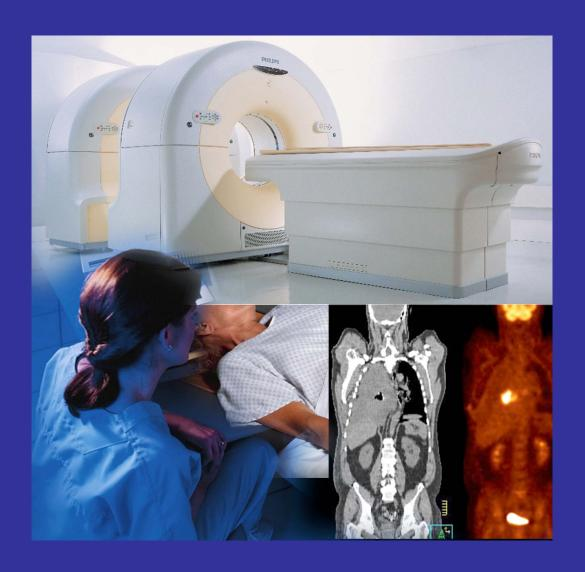

ICES Investigative Report

Quarterly Update - September 2003

PET Literature review and assessment of articles:

Last updated September 2003

Our original report, "Health Technology Assessment of Positron Emission Tomography" was published on May 31, 2001. The report presented the results of a systematic review of the peer-reviewed, gray and web-based PET scanning literature up to December 2000 and is available in the "technical report" section of our web site. Since that time, we have posted regular updates relative to PET scanning. The last update was posted on our web site in May 2003.

This current report has been updated to include literature published up to and including August 1, 2003. As in previous reports, the current update focuses exclusively on clinical applications of PET among 6 commonly occurring categories of cancer: carcinoma of the lung, colorectal carcinoma, squamous carcinoma of the head and neck, carcinoma of the breast, malignant lymphoma, and malignant melanoma. The comprehensive results of our reviews are presented below.

If you have any comments or questions please do not hesitate to contact Susan Garfinkel, Research Coordinator, 416-480-4055 ext. 2869. (mailto:susan.garfinkel@ices.on.ca)

New in this report

■ Tumour-node-metastasis was estimated in fifty patients with proven or suspected non-small-cell lung cancer using PET, CT and integrated PET-CT. Integrated PET-CT provided additional information in 41% of patients. (Section 2.1 and Table 2)

REVIEW PROCESS AND ABSTRACTION CRITERIA

Abstracts of all peer-reviewed articles were reviewed to determine which articles should be photocopied in their entirety. Those articles with original data were evaluated to determine whether they met the inclusion criteria:

- Studies of PET in the diseases of interest (lung cancer, solitary pulmonary nodules, head and neck cancer, breast cancer, lymphoma or Hodgkin's disease, melanoma, colorectal cancer)
- English language studies reporting primary data, published in a peer-reviewed journal; and
- Studies with > 12 human subjects.

Using a grading scheme used by the VA and NHS Health Technology Assessments (HTA) of PET scanning, diagnostic studies were given a rating from A-D (see Table 1) by two independent reviewers. Disagreements among reviewers were resolved by consensus. It was decided a priori that **grade A and B studies** would be given preferential consideration in this review process.

Table 1. Grading Scheme for Diagnostic Studies

| GRADE | CRITERIA |
|-------|--|
| A | Prospective studies with broad generalizability to a variety of patients and no significant flaws in research methods. |
| В | Prospective studies with a narrower spectrum of generalizability, and with only a few flaws that are well described (and impact on conclusions can be assessed). |
| C | Studies with several methods flaws (e.g., small sample size (<35) and retrospective) |
| D | Studies with multiple flaws in methods (e.g., no credible reference standard for diagnosis) |

Adapted from National Health Service Health Technology Assessment, 1999. ²

In addition, the major review articles were hand-searched and back-referenced for additional potentially relevant articles.

1. BREAST CANCER (See Table 1)

1.1 Populations Studied (9 "B" Grade Studies)

a) Pre-operative staging

Rieber et al. ³ compared PET with MR mammography (MRM) in the diagnosis and staging of suspected breast cancer, as confirmed by histological examination. In diagnosis of the primary tumour the sensitivity of PET/MRM was 93/100%. For diagnosis of contralateral tumours, both PET and MRM were 100% sensitive and the specificity of MRM vs. PET was 100 vs. 97.5%.

b) Detection of axillary lymph node metastases

Five studies have compared the results of PET imaging of axillary lymph nodes prior to axillary dissection, with the histological examination of the nodes as the gold standard. Sensitivity ranged from 50% to 94%, specificity from 86% to 100%, positive predictive value 82% to 100%, and negative predictive value from 69% to 95%. ³⁻⁷ PET was 25% sensitive and 97% specific in a more recent study of 70 patients with primary operable breast cancer. The sensitivity of PET was positively related to the tumour load and FDG avidity for the primary tumour. ⁸

b) Detection of bone metastases

A study of 34 patients with carcinoma of the breast compared the PET image of the bones to regular radionuclide bone scanning. The area under the receiver-operating characteristic (ROC) curve was 1.00 for PET and 0.82 for bone scanning (p<0.05). The PET scan changed the treatment recommendation for 4 of 44 patients, compared to what would have been recommended if only information from the bone scanning was available.⁹

c) Early assessment of response to chemotherapy

A study of 30 patients receiving neoadjuvant or primary chemotherapy for carcinoma of the breast underwent PET evaluation before the first course, and after the second and fifth courses of chemotherapy. Regression of PET uptake in the primary tumour or lymph nodes was related to histological evidence of response to therapy. ¹⁰

1.2 Potential impact of PET on processes of care for breast cancer

These clinical applications appear to provide additional information that may be used in the selection of therapy for carcinoma of the breast. It is unclear if PET would replace the utilization of any currently used assessment procedures.

The practice regarding axillary assessment varies widely at present. Some practitioners perform axillary dissection routinely for most patients with newly diagnosed carcinoma of the breast, whereas others perform it only if a sentinel lymph node biopsy is positive. A sentinel node biopsy consists of injecting the patient's breast cancer with a blue dye and nuclear medicine marker 24 hours before surgery. By the time of surgery the injected material has been taken up by the lymph nodes in the axilla. The surgeon can then identify and biopsy the first lymph node in the axilla, which is examined histologically during the operation. Proponents of this technique

maintain that if this node does not contain metastases, then the axilla need not be dissected. There is no evidence to support the routine use of sentinel lymph node biopsy at present, however, a randomized trial of this approach is now underway. For surgeons routinely performing axillary dissection, PET might reduce the rate of axillary dissection in patients with PET-negative axillary imaging. There has been no comparison of PET imaging of the axilla to sentinel lymph node biopsy.

The diagnosis of bone metastases in newly diagnosed patients and patients being followed after treatment of breast cancer is a major clinical issue. In one study, PET appears to be more effective than radionuclide bone scanning in the detection of bone metastases due to carcinoma of the breast. If PET is used instead of bone scan, this would be a major shift in nuclear medicine practice in breast cancer. It is difficult however to draw definitive conclusions from these study results due to the relatively small number of patients included (34 patients).

Neoadjuvant, or primary chemotherapy prior to surgery and/or radiation therapy, at present is applied chiefly in the setting of locally advanced breast cancer, a small subset of the population of newly diagnosed breast cancer patients. It is unclear if information from PET about a poor prognosis or response to chemotherapy would prompt a change in therapy that would improve clinical outcomes (because of the likelihood in this clinical setting that other therapies would also fail).

2. LUNG CANCER (See Table 2)

2.1 Populations Studied (2 "A" Grade, 18 "B" Grade Studies)

a) <u>Diagnosis of the solitary pulmonary nodule</u>

Four prospective, observational studies have demonstrated the effectiveness of PET in distinguishing malignant from benign solitary pulmonary nodules in the settings where CT guided biopsy has failed to make a definitive diagnosis, or where a CT guided biopsy has been contraindicated. The gold standard has been histological evaluation. Sensitivity ranged from 86% to 100%, specificity from 40% to 90%, positive predictive value from 88% to 95%, and negative predictive value from 55% to 100%. ¹¹⁻¹⁴

b) Staging of primary carcinoma of the lung / evaluation of mediastinal lymph nodes

Several recent studies have evaluated the effectiveness of PET in the evaluation of mediastinal lymph nodes in proven or suspected cases of carcinoma of the lung. Evaluation of mediastinal lymph nodes is an important component of estimating the extent of carcinoma of the lung, and the information is frequently used to guide decisions about treatment.

Two random control trials have been performed in which subjects were randomized to have preoperative PET or not. In one study by van Tinteren et al., there was a 51% relative reduction in thoracotomy rate as a result of PET(P=0.003). When patients were randomly assigned to receive conventional work-up (CWU) (n=92) versus conventional work-up and PET (n=92), 41% of patients had a futile thoracotomy in the CWU only group whereas 21% had a futile thoracotomy in the CWU and PET group. On the other hand, in an abstract presented by Boyer

September 2003 4

et al. there was no observed reduction in thoracotomy rate.¹⁶ A sample of 179 patients were assigned to conventional staging (CS) (n=78) versus CS and PET (n=81) and it was reported that 97.5% of patients received thoracotomy in the CS group, compared with 96.4% in the CS and PET group. It appears that the former study stipulated adherence to entire processes of care based on PET results whereas the latter study did not. The former study is an efficacy study; the latter may be a study of the effectiveness of PET. We must await further report of the Boyer et al. study because it has been published in abstract only.

Eight prospective observational studies have indicated that preoperative or pretherapeutic PET imaging is superior to CT, using histological confirmation or refutation as the gold standard. Sensitivity of PET compared to histology ranged from 61% to 98% (for CT 20% to 72%); specificity of PET ranged from 81% to 100% (for CT 60% to 90%); positive predictive value of PET ranged from 64% to 97% (for CT 30% to 64%); negative predictive value of PET ranged from 89% to 98% (for CT 72% to 87%). 17-24

In one prospective observational study, tumour-node-metastasis was estimated in fifty patients with proven or suspected non-small-cell lung cancer using PET, CT and integrated PET-CT. Integrated PET-CT improved the diagnostic accuracy, over PET alone, of tumour staging (p<0.001), node staging (p=0.013) and metastasis staging. Integrated PET-CT provided additional information in 41% of patients.

Two prospective observational studies have failed to find evidence that PET may replace preoperative surgical staging in clinical scenarios where surgical staging is utilized. ^{25;26}

c) <u>Detection of residual or recurrent carcinoma of the lung</u>

A study of 58 patients who had undergone potentially curative treatment for carcinoma of the lung compared PET to CT as predictors of clinical signs or histologic samples of recurrent carcinoma. The sensitivity was 100% for PET vs. 69% for CT; specificity was 98% for each; positive predictive value 93% vs. 90% and negative predictive value 100% vs. 92%.²⁷ Reasonable evidence about the clinical importance of this improvement is lacking at present.

d) Detection of bone metastases from primary carcinoma of the lung

A study of 110 patients compared PET to conventional radionuclide bone scanning for the detection of bone metastases. Using clinical and radiological correlation or clinical evolution as the gold standard, the comparison of PET to bone scan demonstrated the following: sensitivity 90% for each; specificity 98% vs. 61%; positive predictive value 90% vs. 35%; and negative predictive value 98% vs. 96%.²⁸

e) <u>Detection of malignant pleural effusion</u>

A study of 35 patients with proven lung cancer compared PET and CT scanning to cytology/histology in detecting pleural involvement and in detecting malignant involvement of the pleura and/or pleural effusion. Based on histology or clinical follow-up, 18 patients had evidence of malignant effusion , 16 of which were correctly detected by PET. PET correctly ruled out malignancy in 16 of 17 patients based also on histology or clinical follow-up. The sensitivity, specificity and accuracy of PET was thus reported to be 88.8%, 94.1% and 91.4% respectively.²⁹

September 2003 5

2.2 Potential impact of PET on processes of care for carcinoma of the lung

There is evidence for the efficacy of PET in distinguishing benign from malignant solitary pulmonary nodules (SPN). The use of PET in this context would reduce patient morbidity by reducing the number of unnecessary thoracotomies performed for SPN. There is conflicting evidence from random control trials about whether or not preoperative PET among patients with a diagnosis of lung cancer would reduce the number of unnecessary thoracotomies in this setting. Possibly, PET may achieve reductions in the rate of unnecessary thoracotomies only if there is strict adherence to guidelines about processes of care for various results of preoperative PET among patients with a diagnosis of lung cancer.

There is evidence for the efficacy of PET in predicting the histological status of mediastinal lymph nodes and in detecting pleural involvement and malignant pleural effusion in patients with carcinoma of the lung, and that PET is more efficacious than CT. Staging and preoperative procedures prior to attempted resection of carcinoma of the lung vary among practitioners. Among those who use mediastinoscopy as a staging procedure, this procedure would be avoidable if PET were available. Among those who do not use mediastinoscopy and take patients with CT negative mediastinal nodes to resection directly, some thoracotomies might be avoided. It is unclear if the utilization of CT would decrease at all if PET were available, because the anatomical information provided by CT (which is better than that provided by PET) might still be needed. No study has been published evaluating the effect of PET upon the frequency of thoracotomy in this setting.

Although recurrent carcinoma of the lung is usually incurable, residual or recurrent carcinoma may be detected most accurately by PET, and would coincidentally provide better assessment of the possibility of bone metastases which frequently accompany residual or recurrent carcinoma. The number of bone scans would likely decrease.

In addition, PET appears to provide important prognostic information about patients with carcinoma of the lung,³⁰ and might allow radiation therapy for carcinoma of the lung to be designed in a manner which would reduce the amount of normal lung tissue exposed to radiation.^{31;32} However, the impact of this upon clinical outcomes has not been demonstrated.

3. HEAD & NECK CANCER (See Table 3)

3.1 Populations Studied (7 "B" Grade Studies)

a) <u>Detection of metastases from newly diagnosed squamous carcinoma of the head and neck</u> Brink et al. compared preoperative PET to histology from neck dissections for newly diagnosed squamous carcinoma of the head and neck and reported sensitivity = 71% and specificity =92%.³³ Hannah et al. compared preoperative PET to preoperative CT and to histology in the same scenario and reported PET sensitivity 82% compared to CT 81% and PET specificity 100% compared to 80%.³⁴ A study of 71 patients compared preoperative PET, CT and MRI (magnetic resonance imaging) for the detection of neck node metastases, with histological ascertainment as

the gold standard. PET was superior to CT in terms of sensitivity (87% vs. 65%), specificity (94% vs. 47%), PPV (90% vs. 40%) and NPV (93% vs. 72%), and also performed better than MRI.³⁵ In an older prospective study of 48 patients, PET had sensitivity (72%) and specificity (99%) similar to CT (67% and 97% respectively).³⁶ PET may be superior to CT in the pretreatment evaluation of clinically uninvolved lymph nodes in the neck. No study has examined the likelihood that doctors would use this information to alter therapy or to improve outcomes.

A prospective study of 56 head and neck cancer patients reported that PET of the thorax produced additional information in only 1 patient compared to conventional imaging (evidence of otherwise undetected pulmonary metastasis).³⁷

b) Detection of recurrent squamous carcinoma of the head and neck

A study of 44 patients with Stage III or Stage IV head and neck cancer compared follow-up assessment by PET to CT and to clinical examination. Thirty evaluable patients had a complete response to treatment and were followed for signs of recurrence. For the detection of recurrence within 1 year of treatment, PET had a sensitivity of 100% compared to 38% for CT and 44% for clinical examination. All three methods had good to excellent specificity: PET 93%, CT 85%, clinical examination 100%.³⁸ Another prospective study of 44 patients with suspected recurrence of head and neck cancer, found that PET had sensitivity of 96% and specificity of 61%, which was superior to the combination of CT plus MRI (sensitivity 73%, specificity 50%).

3.2 Potential impact of PET on processes of care for squamous carcinoma of the head and neck

More accurate assessment of cervical lymph node metastases has the potential to reduce the frequency of unnecessary lymph node dissections for patients with cancer of the head and neck. For the evaluation of lymph node metastases, PET appears to have superior specificity and may have superior sensitivity compared to CT scanning. It is unclear if adoption of PET would reduce the utilization of CT or MRI. It is also unclear what changes in treatment and outcomes would be observed if implemented. While there are studies of adequate quality of PET test characteristics compared to CT, squamous carcinomas at various anatomic locations of the head and neck have varying probabilities of lymph node metastases, and there has not been sufficient examination of which anatomic cancer sites in the head and neck would or would not be most appropriate for PET.

The ability of PET to identify recurrent disease ^{38;39} seems strong. The routine use of PET to identify recurrent cancer of the head and neck may be appropriate in the following conditions: if conventional methods of diagnosing recurrence are inconclusive and if a recurrence could be cured by subsequent definitive therapy.

4. MALIGNANT LYMPHOMA & HODGKIN'S DISEASE (See Table 4)

4.1 Populations Studied (1 "A" Grade, 4 "B" Grade Studies)

a) Staging of newly diagnosed malignant lymphoma and Hodgkin's disease

The extent of disease, or stage, of Non-Hodgkin's Lymphoma (NHL) or Hodgkin's disease (HD) is a key factor in the choice of therapy. A change in staging assignment can lead to the omission or addition of radiation therapy and can influence decisions regarding the number of chemotherapy cycles needed.

In a prospective study of 44 patients with Hodgkin's disease, changes in stage and treatment recommendation were made for 14% of patients.⁴⁰ Similarly, a study of 42 patients with low grade lymphoma found that if conventional staging (CT and bone marrow biopsy) were replaced by PET scan plus marrow biopsy, 2 patients (5%) would be upstaged, and 3 (7%) would be down-staged. The sensitivity of PET scanning was poor for small lymphocytic lymphoma and for the detection of bone marrow involvement.⁴¹ In contrast, in a series of 50 patients (38 with non-Hodgkin's malignant lymphoma and 12 with Hodgkin's disease) for whom PET was compared to bone marrow biopsy to detect bone marrow involvement, the results for PET were: sensitivity 79%, specificity 76%, positive predictive value 58% and negative predictive value 90%.⁴² A study of 56 patients found that PET scans had better positive predictive value than bone scans for the identification of bony involvement of HD and NHL.⁴³

The currently available information regarding the utility of PET for staging has significant limitations. Many published studies examining PET for staging of HD and NHL are retrospective, or do not adequately describe how the information provided by PET scan results is incorporated with conventional imaging to determine patients' final stage of disease. Interpretation of published studies examining the impact of PET on assigned stage is difficult because of the technical difficulty in obtaining a credible gold standard (i.e. biopsy proof) to verify that disease exisits in areas of abnormal uptake on PET studies. Moreover, most studies define "conventional imaging" as CT alone, whereas many patients in Ontario will also undergo a gallium scan.

b) Evaluation of response to treatment

After completion of therapy, patients treated for NHL and HD may have residual masses detected on CT at anatomic locations that were involved by lymphoma prior to treatment. It is frequently unclear if the residual masses contain potentially active tumour.

Numerous retrospective studies have examined the ability of PET scanning to predict relapse among lymphoma patients following initial therapy. Although many studies have methodological limitations (most often small numbers of patients), there is virtual unanimity in study results, indicating that patients with persistent abnormal uptake on FDG-PET following initial therapy have significantly worse progression-free survival than those with normal post-treatment PET scans.

Naumann et al. examined the value of PET for the assessment of post-treatment residual masses in 58 lymphoma patients (HD = 43, NHL = 15; 51 patients enrolled prospectively). Among HD patients, PET had a PPV of 25% and NPV of 100% for prediction of recurrence. This PPV is lower than that reported in most retrospective series. Among the small number of NHL patients, progression-free survival was significantly worse in those with abnormal PET scans.⁴⁴

September 2003 8

Spaepen et al. reported a prospective study of 70 patients who underwent PET as an early assessment of aggressive non-Hodgkin's lymphoma midway through a course of anthracyline-based chemotherapy. None of 33 cases with persistent abnormality on PET achieved a complete remission whereas 31/37 with a negative PET midway through chemotherapy maintained a continuous complete remission. The difference in overall survival was highly significant p<0.0001. 45

A small (N=24) prospective study found that FDG-PET results also predicted outcome among patients undergoing salvage chemotherapy and autologous stem cell transplant for aggressive NHL.⁴⁶

4.2 Potential impact of PET on processes of care for malignant lymphoma and Hodgkin's disease

We lack evidence about whether the addition of PET to conventional staging investigations would lead to appropriate modifications in treatment for HD or NHL.

Most of the retrospective evidence indicates that an abnormal PET scan following initial therapy is associated with a poor outcome. This conclusion is supported by a recent prospective study indicating that PET midway through anthracycline-based chemotherapy for aggressive NHL clearly distinguishes patients with favourable and unfavourable prognosis. However, it is currently known that gallium scintigraphy, widely available in Ontario, also provides prognostic information in the assessment of response to treatment. Currently there are no data to indicate whether replacing gallium scintigraphy with PET scanning would provide marginally better prognostic information. Also, there are limited data to indicate whether using PET scan results to intensify treatment for poor responders will produce a clinically significant improvement in outcome.

5. MALIGNANT MELANOMA (See Table 5)

5.1 Populations Studied (4 "B" Grade Studies)

a) Staging of newly diagnosed malignant melanoma

A prospective study of newly diagnosed patients with high-risk malignant melanoma (i.e., thickness >1.5 mm or suspected recurrence) compared PET to 'conventional imaging' consisting of radiography, ultrasonography, CT, and MRI. The results for PET compared to 'conventional imaging' were sensitivity, 100% vs. 85%, and specificity 96% vs. 68%. ⁴⁷ In a prospective study of 38 newly diagnosed melanoma patients, staging PET results were compared with pathology results following dissection of 56 lymph node basins. PET sensitivity was 95%; specificity, 84%; accuracy, 91%; positive predictive value, 92%; and negative predicative value, 89%. PET detected 83% of metastases 6-10mm in size, but only 23% of those <6mm. ⁴⁸ Reinhardt et al reported a study of 67 cases, among whom the sensitivity of PET for metastases was 91.7%, specificity 97.7%, positive predictive value 95.6% and negative predictive value 95.5%. ⁴⁹

b) Follow-up of malignant melanoma

The detection of silent metastases among malignant melanoma patients compared PET to 'routine methods' including clinical examination, radiography, CT, ultrasound and serum profiles of liver enzymes. The results for PET compared to 'routine methods' were sensitivity 97% vs. 62%, and specificity 56% vs. 22%. 50

5.2 Potential impact of PET on processes of care for malignant melanoma

It appears that PET may have be superior to conventional imaging in the detection of metastatic disease. However, PET is limited in its ability to detect small (≤ 5 mm) nodal metastases. While the test characteristics of PET in various scenarios of malignant melanoma are favourable, we lack evidence about the nature and magnitude of benefit among these patients.

6. COLORECTAL CANCER (See Table 6)

6.1 Populations Studied (3 "B" Grade Studies)

a) Detection of recurrent/metastatic colorectal carcinoma

Three prospective observational studies of PET imaging of patients with a rising carcino-embryonic antigen serum level after therapy for primary colorectal carcinoma, or with other suspicion for recurrent disease, have compared PET and CT to surgical findings and/or ultimate clinical evaluation of disease. In the detection of hepatic metastases: sensitivity for PET imaging was 93% to 100% (for CT, 87%); specificity for PET imaging was 57% to 98% (for CT, 91%); positive predictive value for PET was 89% to 96% (for CT, 83%); and negative predictive value for PET was 67% to 100% (for CT, 93%). ⁵¹⁻⁵³.

6.2 Potential impact of PET on processes of care for colorectal carcinoma

It is not clear that PET in this context would replace any currently applied investigations; the slightly higher values for PET might slightly reduce the number of unnecessary laparotomies performed in this clinical setting. Ruers et al. 2002 compared PET to conventional imaging and reported that patient care was changed by PET results for 29% of patients.⁵³

7. TABLES

| | | Table 1: BR | | CAN | CER | EAST CANCER (Updated October 15, 2002) | Octo | ber 15, | 2002) | | |
|--------------------------------------|-------|--------------------------------|-----------------|------|-----|--|-------------|--|-------------------------------------|----------------|----------------|
| Setting | Grade | Author | Country | Yr | Pts | Compare | Blind ed | Se / Se (%) | (%) dS / dS | PPV/PPV (%) | NPV/NPV (%) |
| Axillary lymph node staging | В | Greco ⁴ | Italy | 2001 | 167 | Surgery | Yes | 94 | 98 | 84 | 95 |
| Axillary lymph node staging | В | Schirrmeister ⁵ | Germany | 2001 | 117 | Conventional imaging/ | Yes | 79 | 92 | 82 | 79 |
| Axillary lymph node staging | В | Smith ⁶ | Scotland | 8661 | 95 | Histol | Yes | 88 | 26 | 95 | 92 |
| Axillary lymph node staging | В | Yutani ⁷ | Japan | 2000 | 38 | Histol | Yes | 95 | 100 | 100 | 69 |
| Pre-operative staging | В | $ m Rieber^3$ | Germany | 2002 | 42 | PET/Histology MRR/Histolog y | Yes | PT 93/100 Cont 100/100 Nodes 80 | Cont 97.5/10 0 Nodes 95 | ı | 1 |
| Primary operative breast cancer pre- | В | Van der Hoeven ⁸ | Netherlan ds | 2002 | 02 | SNB or ALND | Yes | 25 | 26 | 1 | 1 |
| Bone Metastases | В | Schirrmeister ⁹ | Germany | 1999 | 34 | Bone Scan | Yes | - | - | - | - |
| Response to | В | Smith ¹⁰ | UK | 2000 | 30 | ī | Yes | - | ı | 1 | 1 |
| Chemometry | | 7 1 | | (|]. | 11., 11 | | | | . v. | : |

Legend: Yr=year published; Pts=number of patients; Compare=Comparison modality, Histol=Histology; Se =Sensitivity; Sp=Specificity, PPV=Positive Predictive Value; NPV=Negative Value; -=data unavailable; MRM=MR mammography; PT=Primary tumour; Cont=Contralateral; SNB=sentinal node biopsy;ALND=Axillary Lymph Node Dissection (For Se/Se, Sp/Sp, PPV/PPV and NPV/NPV: single value refers to PET, subsequent values, if any, refer to comparator)

| | | Table 2: | LUN | G CANC | ER (| UNG CANCER (Updated October 15, 2002) | ctober | . 15, 20 | 02) | | |
|------------------------|-----------------|--|-------------|---------------------|-----------|---------------------------------------|----------------|----------------|---------------|-----------------|----------------|
| Setting | Grade | Author | Year | Country | Pts | Comparison | Blinded | Se / Se (%) | (%) | PPV/P PV (%) | NPV/NPV (%) |
| SPN | В | Bury ¹¹ | 1996 | Belgium | 50 | Histol | Yes | 100 | 88 | 94 | 100 |
| SPN | В | Lowe ¹² | 1998 | USA | 68 | CT/Histol | Yes | 92/- | -/06 | -/56 | 84/- |
| SPN | В | Imdahl ¹³ | 2001 | Belgium | 109 | CT/Histol | Yes | 98 | | | |
| SPN | В | Croft ¹⁴ | 2002 | USA | 06 | CT/Histol | Yes | 93 | 40 | 88 | 55 |
| Preop Assess | А | Van Tinteren ¹⁵ | 2002 | Netherlands | 188 | Thoracotomy Rate | 1 | - | 1 | ı | |
| Preop Assess | A | Boyer (Abstract) 16 | 2001 | Australia | 179 | Thoracotomy Rate | ı | - | ı | ı | ı |
| Staging | В | Bury ¹⁷ | 9661 | Belgium | 50 | CT/Histol | Yes | 90/72 | 86/81 | 1 | |
| Staging | В | Chin ¹⁸ | 5661 | NSA | 30 | CT/Histol | Yes | 78/56 | 81/86 | 64/63 | <i>L</i> 8/68 |
| Staging | В | Stokkel ¹⁹ | 6661 | Neth | 33 | CT/Histol | Yes | -/06 | -/26 | -/58 | /86 |
| Staging | В | Gupta ²⁰ | 2000 | NSA | 54 | CT/Histol | Yes | 89/96 | 93/65 | 86/47 | 98/82 |
| Staging | В | Gupta ²¹ | 1999 | NSA | 103 | CT/Histol | Yes | 63/63 | 94/60 | 92/50 | 94/72 |
| Staging | В | Saunders ²² | 1999 | МU | 67 | CT/Histol | Yes | 71/20 | 06/26 | 86/30 | 93/84 |
| Staging | В | Pieterman ²³ | 2000 | Netherlands | 110 | CT | Yes | 91 | 98 | - | - |
| Staging | В | Vesselle ²⁴ | 2002 | USA | 142 | Histol | Yes | 6.08 | 96 | 91.9 | 90.1 |
| Staging | В | Albes ²⁵ | 2002 | Belgium | 40 | CT/bronch/ Med | Yes | 29 | 100 | 1 | 1 |
| Staging | В | Poncelet ²⁶ | 2001 | Belgium | 64 | Mediastin- oscopy | Yes | 67/33 | 85/90.6 | 43/37 | 93.6/89 |
| Staging | В | Lardinois ¹ | 2003 | Switzerland | 50 | Integrated PET-CT | Yes | ı | ı | 1 | 1 |
| Residual Recurrence | В | Bury ²⁷ | 1999 | Belgium | 58 | CT/Relapse | Yes | 100/69 | 86/86 | 93/90 | 100/92 |
| Bone Metastases | В | Bury ²⁸ | 1998 | Belgium | 110 | Bone Scan | Yes | 90/90 | 98/61 | 90/35 | 96/86 |
| Pleural Effusion | В | Gupta ²⁹ | 2002 | USA | 35 | Histol/Cytol | Yes | 88.8 | 94.1 | ı | |
| S=NdS . Puood | solitary pulmor | Legend: SPN=solitary nulmonary nodule: neon assess=preoperative assessment: Y=vear nullished: Pts-number of nations: HistoleHistoleHistoleGrounuted Tomography: Se =Sensitivity: | =nreonerati | ve assessment: Vr=x | Jear nith | lished: Pts-number of r | atients. Histo | 1=Histology. | T=Committed T | S. Adamona | =Sensitivity: |

Legend: SPN=solitary pulmonary nodule; preop assess=preoperative assessment; Yr=year published; Pts-number of patients; Histol=Histolegy; CT=Computed Tomography; Se =Sensitivity; Sp=Specificity; PPV=Positive Predictive Value; NPV=Negative Predictive Value; -=data unavailable; (For Se/Se, Sp/Sp, PPV/PPV and NPV/NPV: single value refers to PET, subsequent values, if any, refer to comparator)

| | | Table 3: HEAD | | NEC | K C/ | ANCER | & NECK CANCER (Updated October 15, 2002) | l Octol | er 15 | 5, 2002 | | |
|--------------------------|-------|------------------------|-------------|------|------|-----------|--|---------|-------------------|-------------------|-------------|----------------|
| Setting | Grade | Author | Country | Yr | Pts | Compare | Outcome | Blinded | Se / Se (%) | (%) dS / dS | PPV/PPV (%) | NPV/NPV (%) |
| Lymph node metastases | В | Brink ³³ | Netherlands | 2002 | 78 | Histology | Lymph nodes metastases | Yes | 86.1 | 92 | 1 | ı |
| Lymph node metastases | В | Hannah ³⁴ | Australia | 2002 | 48 | CT | Lymph Node metastases | Yes | 81/81 | 100/81 | 1 | ı |
| Lymph node metastases | В | Kau ³⁵ | Germany | 2000 | 02 | CT/MRI | ı | Yes | 88/ 59/L8 | 94/47/ 41 | 90/40/51 | 93/72/83 |
| Lymph node metastases | В | Benchaou ³⁶ | Switzerland | 1996 | 48 | CT/Palp | - | Yes | 72/67 /61 | 26 /26/66 | 89/74/72 | 56/56/66 |
| Pulmonary Metastases | В | Keyes ³⁷ | USA | 2000 | 99 | ı | ı | Yes | ı | ı | ı | ı |
| Recurrence | В | Lowe ³⁸ | USA | 2000 | 30 | Imag/Ex | Recur | Yes | 100/3 8/44 | 93/85/ | ı | ı |
| Recurrence | В | Lonneux 39 | Belgium | 2000 | 44 | CT + MRI | ı | Yes | 67/96 | 61/50 | ı | 92/26 |

Legend: Yr=year published; Pts=number of patients; Compare=Comparison modality; CT=Computed Tomography; Recur=Local Recurrence; Se =Sensitivity; Sp=Specificity; PPV=Positive Predictive Value; NPV=Negative Predictive Value; -=data unavailable (For Se/Se, Sp/Sp, PPV/PPV and NPV/NPV: single value refers to PET, subsequent values, if any, refer to comparator)

| | Ta | Table 4: MALIGNANT LYMPHOMA (Updated October 15, 2002) | GNAN | TI | ZMI | PHOMA | . (Updat | ed Octo | ber 1 | 5, 200 |)2) | |
|---------------------------------------|-------|--|------------|------|-----|--|-----------------------|---------|-------------------|----------------|-----|-----------------------|
| Setting | Grade | Grade Author | Country Yr | Yr | Pts | Compare | Outcome | Blinded | Se / Se (%) | Sp / Sp (%) | (%) | PPV/PPV NPV/NPV (%) |
| Staging | В | Bangerter ⁴⁰ | Germany | 1998 | 44 | CT | 1 | Yes | 1 | 1 | 1 | 1 |
| Staging | В | Jerusalem ⁴¹ | Belgium | 2001 | 42 | CT and clinical exam | 1 | Yes | 1 | 1 | 1 | 1 |
| Staging NHL | В | Carr ⁴² | UK | 1998 | 50 | Marrow Biopsy | 1 | Yes | 62 | 92 | 58 | 06 |
| Bone involvement | В | Moog ⁴³ | Germany | 1999 | 95 | Bone Scan | 1 | Yes | 71 | 87 | 71 | 87 |
| Assessing Response to Treatment | A | Spaepen ⁴⁵ | Belgium | 2002 | 70 | Standard Remission evaluation /relapse | Remission /relapse | Yes | 1 | ı | ı | 1 |

Legend: Yr=year published; Pts=Patients; Compare=Comparison modality; Se =Sensitivity; Sp=Specificity; PPV=Positive Predictive Value; NPV=Negative Predictive Value; CT=Computed Tomography; -=data unavailable; (For Se/Se, Sp/Sp, PPV/PPV and NPV/NPV: single value refers to PET, subsequent values, if any, refer to comparator)

| | | Table 5: MALIG | | ANT | MIB | NANT MELANOMA (Updated October 15, 2002) | $\operatorname{IA}\left(\operatorname{\overline{U}pd}\right)$ | ated O | ctober | $\cdot 15, 20$ | 02) | |
|---------|-------|-------------------------|---------|------|-----|--|---|---------|----------------|----------------|---|----------------|
| Setting | Grade | Author | Country | Yr | Pts | Pts Compare | Outcome | Blinded | Se / Se (%) | (%) | Blinded Se / Se Sp / Sp PPV/PPV NPV/NPV (%) (%) (%) (%) (%) | NPV/NPV (%) |
| Staging | В | Rinne ⁴⁷ | Germany | 1998 | 52 | 1998 52 'Routine' | ı | Yes | 100/85 | 85/96 | 1 | 1 |
| Staging | В | Crippa ⁴⁸ | Italy | 2000 | 38 | 2000 38 Histol | ı | Yes | 56 | 84 | 92 | 68 |
| Staging | В | Reinhardt ⁴⁹ | Germany | 2002 | 29 | 2002 67 Histol | Lymph Node Mets | Yes | 91.7 | 7.76 | 92.6 | 95.5 |
| Staging | В | Eigtved ⁵⁰ | Denmark | 2000 | 38 | 2000 38 'Routine' | ı | Yes | 79/16 | 56/22 | 98 | 83 |

Legend: Yr=year published; Pts=number of patients; Compare=Comparison modality; Se =Sensitivity; Sp=Specificity; Signif=Significant difference; PPV=Positive Predictive Value; NPV=Negative Value; Histol=Histology; mets=metastases; -=data unavailable (For Se/Se, Sp/Sp, PPV/PPV and NPV/NPV: single value refers to PET, subsequent values, if any, refer to comparator)

| | | Table 6: COLO | | ECT | AL (| ORECTAL CANCER (Updated October 15, 2002) | R (Upda | ted Oc | tober 1 | 15, 200 | 2) | |
|---------------------|-------|----------------------|----------------------------------|------------|------|---|---------|---------|----------------|-------------------------------|---------------------|----------------|
| Setting | Grade | Author | Country | Yr | Pts | Pts Compare | Outcome | Blinded | Se / Se (%) | Se / Se (%) Sp / Sp (%) | PPV/PPV (%) | NPV/NPV (%) |
| Recurrence | В | Imdahl ⁵¹ | Germany | 2000 71 CT | 71 | CT | Loc Rec | Yes | 88/76 | 68/L8 | 76/81 | 86/93 |
| Recurrence | В | Imdahl ⁵¹ | Germany | 2000 71 | 71 | CT | Liver | ı | 100/87 | 98/91 | 88/96 | 100/93 |
| Recurrence | В | Imdahl ⁵¹ | Germany | 2000 71 CT | 71 | CT | Lung | ı | 94/100 | 100/100 | 100/100 100/100 | 98/100 |
| Liver Metastases | В | Lai ⁵² | Australia | 1996 34 CT | 34 | CT | ı | Yes | 63 | 25 | 68 | 29 |
| Liver Metastases | В | Ruers ⁵³ | Netherlands 2002 51 Conventional | 2002 | 51 | Conven- tional | ı | Yes | 1 | 1 | ı | 1 |

Legend: YI=year published; Pts=number of patients; Compare=Comparison modality; CT=Computed Tomography; Loc Rec=Local Recurrence; Se =Sensitivity; Sp=Specificity; PPV=Positive Predictive Value; NPV=Negative Predictive Value; -=data unavailable (For Se/Se, Sp/Sp, PPV/PPV and NPV/NPV: single value refers to PET, subsequent values, if any, refer to comparator)

Reference List

- 1. Lardinois D, Weder W, Hany TF, Kamel E, Korom S, Seifert B *et al.* Staging of non-small-cell lung cancer with integrated positron-emission tomography and computed tomography. *New England Journal of Medicine* 2003;**348**:2500-7.
- 2. Robert G, Milne R. Positron emission tomography: establishing priorities for health technology assessment. *Health Technol. Assess.* 1999;**3**:1-54.
- 3. Rieber A, Schirrmeister H, Gabelmann A, Nuessle K, Reske S, Kreienberg R *et al.* Preoperative staging of invasive breast cancer with MR mammography and/or PET: boon or bunk? *British Journal of Radiology* 2002;**75**:789-98.
- 4. Greco M, Crippa F, Agresti R, Seregni E, Gerali A, Giovanazzi R *et al.* Axillary lymph node staging in breast cancer by 2-fluoro-2-deoxy-D-glucose-positron emission tomography: clinical evaluation and alternative management. *Journal of the National Cancer Institute* 2001;**93**:630-5.
- 5. Schirrmeister H, Kuhn T, Guhlmann A, Santjohanser C, Horster T, Nussle K *et al.* Fluorine-18 2-deoxy-2-fluoro-D-glucose PET in the preoperative staging of breast cancer: comparison with the standard staging procedures. *European Journal of Nuclear Medicine* 2001;**28**:351-8.
- 6. Smith IC, Ogston KN, Whitford P, Smith FW, Sharp P, Norton M *et al.* Staging of the axilla in breast cancer: accurate in vivo assessment using positron emission tomography with 2-(fluorine-18)-fluoro-2-deoxy-D-glucose. *Ann Surg* 1998;**228**:220-7.
- 7. Yutani K, Shiba E, Kusuoka H, Tatsumi M, Uehara T, Taguchi T *et al.* Comparison of FDG-PET with MIBI-SPECT in the detection of breast cancer and axillary lymph node metastasis. *J Comput.Assist.Tomogr.* 2000;**24**:274-80.
- 8. van der Hoeven JJM, Hoekstra OS, Comans EFI, Pijpers R, Boom RPA, van Geldere D *et al.* Determinants of diagnostic performance of [f-18]fluorodeoxyglucose positron emission tomography for axillary staging in breast cancer. *Annals of Surgery* 2002;**236**:619-24.
- 9. Schirrmeister H, Guhlmann A, Kotzerke J, Santjohanser C, Kuhn T, Kreienberg R *et al*. Early detection and accurate description of extent of metastatic bone disease in breast cancer with fluoride ion and positron emission tomography. *J Clin Oncol* 1999;**17**:2381-9.
- 10. Smith IC, Welch AE, Hutcheon AW, Miller ID, Payne S, Chilcott F *et al.* Positron emission tomography using [(18)F]-fluorodeoxy-D-glucose to predict the pathologic response of breast cancer to primary chemotherapy. *J Clin Oncol* 2000;**18**:1676-88.

- 11. Bury T, Dowlati A, Paulus P, Corhay JL, Benoit T, Kayembe JM *et al.* Evaluation of the solitary pulmonary nodule by positron emission tomography imaging. *Eur Respir.J* 1996;**9**:410-4.
- 12. Lowe VJ, Fletcher JW, Gobar L, Lawson M, Kirchner P, Valk P *et al.* Prospective investigation of positron emission tomography in lung nodules. *J Clin Oncol* 1998;**16**:1075-84.
- 13. Imdahl A, Jenkner S, Brink I, Nitzsche E, Stoelben E, Moser E *et al.* Validation of FDG positron emission tomography for differentiation of unknown pulmonary lesions. *European Journal of Cardio-Thoracic Surgery* 2001;**20**:324-9.
- 14. Croft DR, Trapp J, Kernstine K, Kirchner P, Mullan B, Galvin J *et al.* FDG-PET imaging and the diagnosis of non-small cell lung cancer in a region of high histoplasmosis prevalence. *Lung Cancer.36(3):297-301.*, 2002.
- 15. van Tinteren H, Hoekstra OS, Smit EF, van den Bergh JHAM, Schreurs AJM, Stallaert RALM *et al.* Effectiveness of positron emission tomography in the preoperative assessment of patients with suspected non-small-cell lung cancer: the PLUS multicentre randomized trial. *The Lancet* 2002;**359**:1388-92.
- 16. Boyer, M. J., Viney, R., Fulham, M., King, M., McCaughan, B., Kenny, P., Pollicino, C., and MacLean, J. A Randomised Trial of Conventional Staging (CS) with or without positron Emission Tomography (PET) in Patients (Pts) with Stage 1 or 2 Non-Small Cell Lung Cancer (NSCLC). American Society of Clinical Oncology. www.asco.org/cgibin/prof/abst01.pl?absno=1233&div=0031&year=01abstracts. 2001.

Ref Type: Conference Proceeding

- 17. Bury T, Paulus P, Dowlati A, Corhay JL, Weber T, Ghaye B *et al.* Staging of the mediastinum: value of positron emission tomography imaging in non-small cell lung cancer. *Eur Respir.J* 1996;**9**:2560-4.
- 18. Chin RJ, Ward R, Keyes JW, Choplin RH, Reed JC, Wallenhaupt S *et al*. Mediastinal staging of non-small-cell lung cancer with positron emission tomography. *Am J Respir.Crit.Care Med* 1995;**152**:2090-6.
- 19. Stokkel MP, Bakker PF, Heine R, Schlosser NJ, Lammers JW, Van R *et al.* Staging of lymph nodes with FDG dual-headed PET in patients with non-small-cell lung cancer. *Nucl.Med Commun.* 1999;**20**:1001-7.
- 20. Gupta NC, Graeber GM, Bishop HA. Comparative efficacy of positron emission tomography with fluorodeoxyglucose in evaluation of small (<1 cm), intermediate (1 to 3 cm), and large (>3 cm) lymph node lesions. *Chest* 2000;**117**:773-8.
- 21. Gupta NC, Graeber GM, Rogers JS, Bishop HA. Comparative efficacy of positron emission tomography with FDG and computed tomographic scanning in preoperative staging of non-small cell lung cancer. *Ann Surg* 1999;**229**:286-91.

- 22. Saunders CA, Dussek JE, O'Doherty MJ, Maisey MN. Evaluation of fluorine-18-fluorodeoxyglucose whole body positron emission tomography imaging in the staging of lung cancer. *ANN THORAC SURG* 1999;**67**:790-7.
- 23. Pieterman RM, van Putten JW, Meuzelaar JJ, Mooyaart EL, Vaalburg W, Koeter GH *et al.* Preoperative staging of non-small-cell lung cancer with positron- emission tomography. *N Engl J Med* 2000;**343**:254-61.
- 24. Vesselle H, Pugsley JM, Vallieres E, Wood DE. The impact of fluorodeoxyglucose F 18 positron-emission tomography on the surgical staging of non-small cell lung cancer. *Journal of Thoracic & Cardiovascular Surgery*. 124(3):511.-9, 2002.
- 25. Albes JM, Dohmen BM, Schott U, Schulen E, Wehrmann M, Ziemer G. Value of positron emission tomography for lung cancer staging. *European Journal of Surgical Oncology* 2002;**28**:55-62.
- 26. Poncelet AJ, Lonneux M, Coche E, Weynand B, Noirhomme P, The G. PET-FDG scan enhances but does not replace preoperative surgical staging in non-small cell lung carcinoma. *European Journal of Cardio-Thoracic Surgery* 2001;**20**:468-74discussion.
- 27. Bury T, Corhay JL, Duysinx B, Daenen F, Ghaye B, Barthelemy N *et al.* Value of FDG-PET in detecting residual or recurrent nonsmall cell lung cancer. *Eur Respir.J* 1999;**14**:1376-80.
- 28. Bury T, Barreto A, Daenen F, Barthelemy N, Ghaye B, Rigo P. Fluorine-18 deoxyglucose positron emission tomography for the detection of bone metastases in patients with non-small cell lung cancer. *Eur J Nucl.Med* 1998;**25**:1244-7.
- 29. Gupta NC, Rogers JS, Graeber GM, Gregory JL, Waheed U, Mullet D *et al.* Clinical role of f-18 fluorodeoxyglucose positron emission tomography imaging in patients with lung cancer and suspected malignant pleural effusion. *Chest.122.(6):1918.-24*, 2002.
- 30. Vansteenkiste JF, Stroobants SG, Dupont PJ, De Leyn PR, Verbeken EK, Deneffe GJ *et al.* Prognostic importance of the standardized uptake value on (18)F-fluoro-2-deoxy-glucose-positron emission tomography scan in non-small-cell lung cancer: An analysis of 125 cases. Leuven Lung Cancer Group. *J Clin Oncol* 1999;17:3201-6.
- 31. Nestle U, Walter K, Schmidt S, Licht N, Nieder C, Motaref B *et al.* 18F-deoxyglucose positron emission tomography (FDG-PET) for the planning of radiotherapy in lung cancer: high impact in patients with atelectasis [see comments]. *Int J Radiat Oncol Biol Phys* 1999;44:593-7.
- 32. Vanuytsel LJ, Vansteenkiste JF, Stroobants SG, De Leyn PR, De Wever W, Verbeken EK *et al.* The impact of (18)F-fluoro-2-deoxy-D-glucose positron emission tomography (FDG-PET) lymph node staging on the radiation treatment volumes in patients with non-small cell lung cancer. *Radiother.Oncol* 2000;**55**:317-24.

- 33. Brink I, Klenzner T, Krause T, Mix M, Ross UH, Moser E *et al*. Lymph node staging in extracranial head and neck cancer with FDG PET--appropriate uptake period and size-dependence of the results. *Nuclear-Medizin*. 2002;**41**:108-13.
- 34. Hannah A, Scott AM, Tochon-Danguy H, Chan JG, Akhurst T, Berlangieri S *et al*. Evaluation of 18 F-fluorodeoxyglucose positron emission tomography and computed tomography with histopathologic correlation in the initial staging of head and neck cancer. *Annals of Surgery*. 236. (2):208.-17, 2002.
- 35. Kau RJ, Alexiou C, Laubenbacher C, Werner M, Schwaiger M, Arnold W. Lymph node detection of head and neck squamous cell carcinomas by positron emission tomography with fluorodeoxyglucose F 18 in a routine clinical setting. *Arch Otolaryngol.Head Neck Surg* 1999;**125**:1322-8.
- 36. Benchaou M, Lehmann W, Slosman DO, Becker M, Lemoine R, Rufenacht D *et al*. The role of FDG-PET in the preoperative assessment of N-staging in head and neck cancer. *Acta Otolaryngol.(Stockh.)* 1996;**116**:332-5.
- 37. Keyes JWJ, Chen MY, Watson NEJ, Greven KM, McGuirt WF, Williams *et al.* FDG PET evaluation of head and neck cancer: value of imaging the thorax. *Head Neck* 2000;**22**:105-10.
- 38. Lowe VJ, Boyd JH, Dunphy FR, Kim H, Dunleavy T, Collins BT *et al.* Surveillance for recurrent head and neck cancer using positron emission tomography. *J Clin Oncol* 2000;**18**:651-8.
- 39. Lonneux M, Lawson G, Ide C, Bausart R, Remacle M, Pauwels S. Positron emission tomography with fluorodeoxyglucose for suspected head and neck tumor recurrence in the symptomatic patient. *Laryngoscope* 2000 Sep;110(9):1493.-7 2000;110:1493-7.
- 40. Bangerter M, Moog F, Buchmann I, Kotzerke J, Griesshammer M, Hafner *et al.* Wholebody 2-[18F]-fluoro-2-deoxy-D-glucose positron emission tomography (FDG-PET) for accurate staging of Hodgkin's disease. *ANN ONCOL* 1998;**9**:1117-22.
- 41. Jerusalem G, Beguin Y, Najjar F, Hustinx R, Fassotte MF, Rigo P *et al.* Positron emission tomography (PET) with 18F-fluorodeoxyglucose (18F-FDG) for the staging of low-grade non-Hodgkin's lymphoma (NHL). *Annals of Oncology* 2001;**12**:825-30.
- 42. Carr R, Barrington SF, Madan B, O'Doherty MJ, Saunders CA, van d *et al.* Detection of lymphoma in bone marrow by whole-body positron emission tomography. *Blood* 1998;**91**:3340-6.
- 43. Moog F, Kotzerke J, Reske SN. FDG PET can replace bone scintigraphy in primary staging of malignant lymphoma. *J Nucl.Med* 1999;**40**:1407-13.
- 44. Naumann R, Vaic A, Beuthien-Baumann B, Bredow J, Kropp J, Kittner T *et al*. Prognostic value of positron emission tomography in the evaluation of post-treatment

- residual mass in patients with Hodgkin's disease and non-Hodgkin's lymphoma. *British Journal of Haematology* 2001;**115**:793-800.
- 45. Spaepen K, Stroobants S, Dupont P, Vandenberghe P, Thomas J, De Groot T *et al*. Early restaging positron emission tomography with (18)F-fluorodeoxyglucose predicts outcome in patients with aggressive non-Hodgkin's lymphoma. *Annals of Oncology*. 13(9):1356.-63, 2002.
- 46. Cremerius U, Fabry U, Wildberger JE, Zimny M, Reinartz P, Nowak B *et al*. Pretransplant positron emission tomography (PET) using fluorine-18-fluoro-deoxyglucose (FDG) predicts outcome in patients treated with high-dose chemotherapy and autologous stem cell transplantation for non-Hodgkin's lymphoma. *Bone Marrow Transplantation*. 30(2):103-11, 2002.
- 47. Rinne D, Baum RP, Hor G, Kaufmann R. Primary staging and follow-up of high risk melanoma patients with whole-body 18F-fluorodeoxyglucose positron emission tomography: results of a prospective study of 100 patients [see comments]. *Cancer* 1998;82:1664-71.
- 48. Crippa F, Leutner M, Belli F, Gallino F, Greco M, Pilotti S *et al*. Which kinds of lymph node metastases can FDG PET detect? A clinical study in melanoma. *J Nucl Med* 2000;**41**:1491-4.
- 49. Reinhardt MJ, Kensy J, Frohmann JP, Willkomm P, Reinhold U, Grunwald F *et al.* Value of tumour marker S-100B in melanoma patients: a comparison to 18F-FDG PET and clinical data. *Nuclear-Medizin.* 2002;**41**:143-7.
- 50. Eigtved A, Andersson AP, Dahlstrom K, Rabol A, Jensen M, Holm S *et al*. Use of fluorine-18 fluorodeoxyglucose positron emission tomography in the detection of silent metastases from malignant melanoma. *Eur J Nucl.Med* 2000;**27**:70-5.
- 51. Imdahl A, Reinhardt MJ, Nitzsche EU, Mix M, Dingeldey A, Einert A *et al.* Impact of 18F-FDG-positron emission tomography for decision making in colorectal cancer recurrences. *Langenbecks.Arch Surg* 2000;**385**:129-34.
- 52. Lai DT, Fulham M, Stephen MS, Chu KM, Solomon M, Thompson JF *et al.* The role of whole-body positron emission tomography with [18F]fluorodeoxyglucose in identifying operable colorectal cancer metastases to the liver. *Arch Surg* 1996;**131**:703-7.
- 53. Ruers TJM, Langenhoff BS, Neeleman N, Jager GJ, Strijk S, Wobbes TH *et al.* Value of Positron Emission Tomography With [F-18]Fluorodeoxyglucose in Patients With Colorectal Liver Metastases: A Prospective Study. *Journal of Clinical Oncology* 2002;**20**:388-95.